

Specific imaging of bacterial infection: a translational approach using positron emission tomography and gallium-68-labeled maltohexaose

Sophie M. Wegener¹✉, Desiree Weiberg¹, James T. Thackeray¹, Christoph P. Czerner¹, Jasmin S. Hanke², Jan D. Schmitto², Geerd-Jürgen Meyer¹, Jens P. Bankstahl¹, Arjang Ruhparwar², Frank M. Bengel¹ and Tobias L. Ross¹

1. Department of Nuclear Medicine, Hannover Medical School; Carl-Neuberg-Str. 1, 30625 Hannover, Germany.

2. Department of Cardiac, Thoracic, Transplantation and Vascular Surgery, Hannover Medical School, Carl-Neuberg-Str. 1, 30625 Hannover, Germany.

✉ Corresponding author: email: Wegener.sophie@mh-hannover.de.

© The author(s). This is an open access article distributed under the terms of the Creative Commons Attribution License (<https://creativecommons.org/licenses/by/4.0/>). See <https://ivyspring.com/terms> for full terms and conditions.

Received: 2025.09.26; Accepted: 2026.02.14; Published: 2026.03.30

Abstract

Rationale: Direct visualization of the presence and biological activity of bacterial pathogens in infectious foci may be of considerable value for individualized infection medicine. We hypothesized that a positron-emitting maltodextrin radiotracer [⁶⁸Ga]Gallium-DOTA-maltohexaose ([⁶⁸Ga]Ga-DMALTO) could sensitively and translationally distinguish between bacterial infection and aseptic inflammation in a clinical application.

Methods: A new radiosynthesis of [⁶⁸Ga]Ga-DMALTO was established and transferred to an automated good manufacturing practice-compatible automated setting. [⁶⁸Ga]Ga-DMALTO was analyzed *in vitro* in bacterial strains and macrophages followed by *in vivo* positron emission tomography (PET) in healthy/infected/inflamed mouse models. Finally, it was examined in an early clinical application in patients with left-ventricular assist device infection, requiring precise localization of infection foci.

Results: A robust, high-yield radiosynthesis of [⁶⁸Ga]Ga-DMALTO was established and *in vitro*-assays confirmed specific uptake in bacteria with no uptake in macrophages. In mouse models, [⁶⁸Ga]Ga-DMALTO was rapidly cleared via renal excretion with minimal background in healthy tissue. In the presence of Gram-negative (*Escherichia coli*) or Gram-positive (*Bacillus subtilis*) bacterial infection the [⁶⁸Ga]Ga-DMALTO signal was specifically located in infected hindlimbs, which was not observed in sterile inflammation models. By contrast, the standard clinical tracer 2-[¹⁸F]Fluoro-2-deoxy-D-glucose ([¹⁸F]FDG) did not distinguish between infection and aseptic inflammation. The clinical application of [⁶⁸Ga]Ga-DMALTO in patients with left-ventricular assist device infection confirmed renal clearance and low background, and demonstrated specific accumulation in proven infectious foci along the driveline path. In comparison with [¹⁸F]FDG, focal [⁶⁸Ga]Ga-DMALTO uptake was reproducible but less intense, supporting a complementary role for the *in vivo* imaging of viable bacterial burden and host inflammatory responses.

Conclusions: The hypothesis-generating results of our work lay the foundation for future studies determining the specific benefit of bacteria-targeted *in vivo* imaging for clinical decision making and anti-infectious therapy guidance.

Keywords: positron emission tomography, molecular imaging, infection, maltodextrins, bacteria-targeted imaging

Introduction

In complex clinical situations such as fever of unknown origin [1] or suspected infection of cardiovascular or other implants [2], standard approaches such as clinical examination, blood testing, and morphologic imaging have limited diagnostic certainty. Radionuclide-based molecular imaging can localize sites of inflammation and provide functional readouts of host immune cell

recruitment and metabolism. Established probes such as technetium-99m- or indium-111-labeled autologous white blood cells for single photon emission computed tomography (SPECT), as well as [¹⁸F]FDG for positron emission tomography (PET), image inflammatory processes by targeting activated immune cells and metabolic activity, rather than the infectious agent itself [3]. Consequently, the resulting

imaging signal may not reliably distinguish bacterial, viral, and other pathogen-driven infections from aseptic inflammation associated with non-infectious tissue injury and repair, such as after surgical procedures. Given the increasing incidence and complexity of bacterial infections, there is an unmet clinical need for specific molecular imaging agents for bacteria [4]. An imaging signal that directly identifies the infection location and bacterial burden may compliment or replace techniques targeting the inflammatory host response, thereby refining therapeutic decision-making.

Specific targeting of infected lesions can be based on peptides [5, 6], antibodies [7], macrophage targeting [8, 9], or targeting the pathogens themselves with small molecules [10-12]. Maltodextrins are a major energy source for bacteria and they are internalized through the bacteria-specific maltodextrin-transporter pathway, which is absent from mammalian cells. Accordingly, radiolabeled maltodextrins may be particularly suitable probes for specific imaging of bacteria. Several experimental studies suggested that radiolabeled maltohexaose is a suitable compound for imaging of bacteria using multiple modalities, but clinical translation has not yet been established [13-15].

We hypothesized that radiolabeled maltohexaose is the perfect translational agent to bridge the clinical gap of bacteria-targeted *in vivo* imaging in individualized infection medicine. It would provide a quantitative and selective indication of bacterial infection and higher sensitivity than conventional imaging of the immune response. We established the radiosynthesis of [⁶⁸Ga]Ga-labeled DOTA-maltohexaose ([⁶⁸Ga]Ga-DMALTO), and tested tracer specificity for bacteria initially *in vitro* and in *in vivo* mouse models. Next, a good manufacturing practice (GMP)-compliant procedure was developed for human application, and subsequently used in the clinical setting of patients with left ventricular assist device (LVAD) infection [16].

Materials and Methods

Study design: This project was designed as a translational effort, integrating *in vitro* studies, *in vivo* experimental animal work, and early clinical investigations.

In vitro work included the development of tracer synthesis and evaluation of the radiotracer in bacterial and mammalian cell cultures. All *in vitro* experiments were performed in triplicate unless otherwise specified.

Experimental animal studies were performed in representative models of hindlimb infection and

aseptic inflammation with unaffected contralateral hindlimbs serving as internal controls. The study design was exploratory, and owing to the novel nature of the tested compound, no formal power calculation was performed. Sample sizes ranged from $n = 3 - 10$ per experimental group, as specified in the respective sections, and were based on common practice in prior work from our laboratory and other using small animal PET imaging of novel radiopharmaceuticals.

Clinical application was observational in an LVAD patient group where clinical PET imaging is indicated and where the German Pharmaceutical Act specifically enables clinical application of novel compounds. An exploratory analysis of the patient data was conducted using methodologies analogous to those employed in the experimental animal studies.

Materials: Chemicals were purchased from Sigma-Aldrich (St. Louis, USA), Dako (Agilent Technologies, CA, USA) or Merck Millipore (Darmstadt, Germany). Propargyl-DOTA-tris(tBu)ester was purchased from CheMatech (Dijon, France). Strata-X 33 μ polymeric cartridges were purchased from Phenomenex (Aschaffenburg, Germany) and Microsep Advance Centrifugal Device (0.2 μ m) was from Pall Life Science (Port Washington, NY, USA).

Synthesis of DOTA-conjugated maltohexaose: The synthesis of DOTA-maltohexaose was performed by copper(I)-catalyzed cycloaddition between an azide-functionalized maltohexaose (synthesized in a four-step method as described previously [17]) and propargyl-DOTA-tris(tBu)ester [18, 19]. A solution of CuSO₄ (7.48 μ mol) and sodium ascorbate (15.00 μ mol) was dropped into a solution of azide-functionalized maltohexaose (2.67 μ mol) and propargyl-DOTA-tris(tBu)ester (3.75 μ mol) in *tert*BuOH:water (1:1). After complete reaction, purification was performed on a Strata-X cartridge followed by precipitation of CuS and complete deprotection of DOTA-maltohexaose.

Radiochemistry of [⁶⁸Ga]Ga-DMALTO: Labeling was performed using the eluate from an Obninsk [⁶⁸Ge]Ge/[⁶⁸Ga]Ga generator from Eckert & Ziegler (Berlin, Germany). The [⁶⁸Ge]Ge/[⁶⁸Ga]Ga generator was eluted with 0.1 M HCl and purified and concentrated on a strong anion exchange resin as described previously [20]. Labeling of DOTA-maltohexaose was achieved in 1.5M HEPES buffer at 100 °C for 10 min. The obtained [⁶⁸Ga]Ga-DMALTO ([⁶⁸Ga]Ga-DOTA-maltohexaose) was used without any further purification. Quality control was achieved with radio-thin layer chromatography (TLC) [aluminum TLC plates, NH₂-modified silica gel coated from Merck

(Darmstadt, Germany) with citrate buffer as mobile phase, $R_f = 1$]. Radio-TLC and metabolism studies were validated with additional radio-high performance liquid chromatography (HPLC). A NUCLEODUR NH₂-RP HPLC column (Macherey-Nagel, Düren, Germany) was used with a gradient of 50 – 100% citrate buffer and 50 – 0% acetonitrile for 0 – 10 min and 100% citrate buffer for 10 – 13 min with a retention time of 4.5 min for [⁶⁸Ga]Ga-DMALTO. The early peak between 0 – 1 minute is the reference control peak, which comes from a first activity detector pass of the full sample without any retention on the HPLC column. The subsequent time course then reflects radioactivity after retention on the HPLC column.

Animal models: All animal experiments were conducted with the approval of the local authorities (approval no. 33.12-42502-04-15/1824), and in accordance with the European and German Animal Welfare Law. Sixty-eight male C57Bl/6N mice from Charles River (Germany) with a body weight of 26.8 ± 2.9 g were housed with a 14 h/10 h light/dark cycle with standard laboratory diet and water ad libitum. Animals were separated in three subgroups: healthy (no treatment), infected, and inflamed animals.

Infected hindlimb animal model: Bacterial strains *Escherichia coli* K12 (MG1655, ATCC 47076) and *Bacillus subtilis* (ATCC 23857) were grown in Difco LB Broth, Miller (Luria-Bertani) from BD (New Jersey, USA) overnight shaking at 37 °C. Bacterial strains were chosen to cover Gram-positive and -negative strains, while staying in Biosafety Level 1 to comply with our laboratory specifications. Bacteria were then subcultured into fresh LB and grown until log phase ($A_{600} = 0.5$). Mice were anesthetized by isoflurane and 30 µL of a bacteria suspension [$10^5 - 10^7$ colony forming units (CFU) in saline] was injected into the left *gastrocnemius* [14, 17]. As a negative control, 30 µL of saline was injected into the right *gastrocnemius*.

Inflamed hindlimb animal model: Mice were anesthetized by isoflurane and 30 µL of lipopolysaccharide (LPS, *Escherichia coli* 0111:B4, Sigma-Aldrich, St. Louis, USA) in saline (0.9 mg/mL) was injected in the left *gastrocnemius* [17]. As a negative control, 30 µL saline was injected in the right *gastrocnemius*.

Small animal PET/CT imaging: Under isoflurane anesthesia, mice were positioned on a mouse bed with stretched and fixed hind legs. Radiotracers (10.8 ± 2.0 MBq [⁶⁸Ga]Ga-DMALTO or 8.9 ± 1.1 MBq [¹⁸F]FDG) were administered via the lateral tail vein. Dynamic PET was acquired over 60 min and static PET was acquired 50 – 60 min after radiotracer application on a Siemens Inveon small animal PET/CT (Knoxville, TN, USA). Dynamic PET

scans were recorded in 32 frames (5×2, 4×5, 3×10, 8×30, 5×60, 4×300 und 3×600 s). All attenuation-corrected images were reconstructed to a 128 × 128 × 159 matrix (0.78 × 0.78 × 0.80 mm) using an iterative algorithm (ordered subset expectation maximization 3D; maximum a posteriori; 2 OSEM iterations; 18 MAP iterations, $\beta = 1$). Biodistribution studies were obtained from PET data. For evaluation of activity in affected muscles, a volume of interest (VOI) was defined manually. The size was constant and the position of the VOI was first adapted via CT image, so that the VOI did not reach into the tibia or knee joint. Secondly, the VOI was adjusted via PET images around fibula or above the tibia when the leg was strongly swollen. Reproducibility was ensured through two independent analysts (Figure S3). Based on these VOIs, the percentage of injected dose per gram tissue (%ID/g) was calculated [voxel intensity (Bq/g) over the injected dose (Bq) × 100%].

Metabolite analysis: Under isoflurane anesthesia, healthy mice were administered [⁶⁸Ga]Ga-DMALTO (11.0 ± 1.6 MBq) through a tail vein and were sacrificed after 5, 10, 15, 20 or 60 min. Blood and urine samples were collected and analyzed via radio-TLC and -HPLC.

Histology: After PET/CT scans, mice were perfused with formalin under ketamine/xylazine anesthesia and the *gastrocnemii* were collected, embedded in Tissue-Tek O.C.T Compound and sliced (10 µm) (21). The randomly chosen slices were stained with a BBL Gram Stain Kit (Becton, Dickinson and Company; Franklin Lakes, USA) or, immunostained with antibodies against Ly6G (Biotin anti-mouse Ly-6G, Clone 1A8, BioLegend, CA, USA) or CD68 (Rat anti Mouse CD68:Biotin, Bio-Rad Laboratories, CA, USA).

Bacterial radiolabeling: Bacteria were grown overnight shaking at 37 °C in LB. Bacteria were then subcultured into fresh LB and grown until log phase ($A_{600} = 0.5$) [17, 21]. Twenty nmol (10 MBq) [⁶⁸Ga]Ga-DMALTO was added to 1 mL of this bacteria solution (10^8 CFU) and incubated for 1 h at 37 °C in a shaking incubator. Afterwards, the bacteria were filtered through Microsep Advance Centrifugal Device and washed three times with ice cold PBS. Radioactivity was measured in a 2470 WIZARD² gamma counter from PerkinElmer (Waltham, MA, USA) with a standard dilution (1%) of the injected dose for calculation of uptake. Bacteria were lysed with lysozyme [300 µg/mL lysozyme (Sigma-Aldrich, St. Louis, USA) with 0,5 mM Pefabloc SC (Sigma-Aldrich, St. Louis, USA)] to determine the protein concentration by Bradford protein assay.

Mammalian cell radiolabeling: Human monocyte cells THP-1 (ATCC TIB-202) were grown in

Gibco RPMI 1640 medium (ThermoFisher Scientific, Waltham, MA, USA) containing 10% fetal calf serum, 50 nM beta-mercaptoethanol and 1% penicillin/streptomycin and 1% L-glutamine, and then seeded onto fibronectin-coated 6 w bell plates (10^6 cells per well). Cells were differentiated into macrophages with RPMI 1640 medium supplemented with 20% FCS and macrophage colony-stimulating factor (M-CSF, 100 ng/ml) for 4 days [22-24]. Subsequently, the differentiation medium was replaced with normal growth media. Cells were incubated with 0.2 nmol (100 kBq/well) [^{68}Ga]Ga-DMALTO for 1 h at 37 °C. Following incubation, cells were washed twice with ice cold PBS and lysed in lysis buffer (150 mM NaCl, 1% Triton-X-100, 0.5% sodium deoxycholate, 0.1% sodium dodecyl sulfate, 50 mM Tris, pH 8.0). Cell lysates were counted in a gamma counter, with a standard dilution (1%) of the injected dose for calculation of uptake and the protein concentration was determined by Bradford protein assay.

GMP-production of [^{68}Ga]Ga-DMALTO: [^{68}Ga]Ga-DMALTO was prepared in compliance with GMP for clinical application. The radiosynthesis was performed on a GAIA GMP automated radiosynthesizer (Elysia-raytest, Straubenhardt, Germany) connected to a [^{68}Ge]Ge/[^{68}Ga]Ga generator (0.74 - 1.85 GBq Galli Ad, IRE-Elit, Fleuru, Belgium) equipped with a sterile, single-use cassette and reagent kit (ABX, Radeberg, Germany). A standardized labeling sequence with 30 nmol of DMALTO was used (for details see Figure S4). The decay corrected radiochemical yield at the end of the synthesis was found to be 75% (59 - 98%) with a coefficient of variation of 0.195. The quality control was performed analogous to the radiochemistry of [^{68}Ga]Ga-DMALTO for *in vitro* and small animal PET/CT ($\geq 95\%$ [^{68}Ga]Ga-DMALTO). Production batches were further tested for pH (4.0 - 5.5), sterility, bacterial endotoxins (<10 I.E./mL), residual solvents (<50 mg/mL ethanol) and radionuclide purity (γ -spectroscopy, $\geq 99.999\%$ of Ga-68). For validation of the radio-TLC additional radio-HPLC (see Figure S1 and S2) was performed.

Clinical study population: The study group consisted of 8 LVAD recipients (2 women, 6 men; age, 54.9 ± 19.7 years; range 24.9-77.9 years) who had been referred to our institution for an [^{18}F]FDG PET/CT. LVAD recipients with end-stage heart failure are particularly prone to device-related infections because the driveline, which connects the external battery pack to the internal pump, provides a pathway for bacterial entry, colonization of device components, and biofilm formation. Symptoms of LVAD infection are nonspecific, while MRI and CT investigations are

artifact-prone, and therefore the depth of infection is difficult to evaluate. Hence, LVAD infection has emerged as an accepted clinical indication for [^{18}F]FDG scans, where the involvement of internal components of the device indicates elevated risk and justifies surgical revision or even a very risky pump replacement. However, any type of surgery, manipulation for probe sampling, or mechanical tissue irritation by implant components will result in (sterile) activation of the immune system, making the [^{18}F]FDG signal nonspecific and difficult to interpret. Hence, this critical patient group was chosen as a very suitable setting for the implementation of bacteria-specific PET imaging with [^{68}Ga]Ga-DMALTO, in order to improve upon the [^{18}F]FDG signal by providing pathogen-specific imaging. The [^{68}Ga]Ga-DMALTO PET/CT scan occurred at an interval of 6.5 ± 12 days [mean interval \pm standard deviation (SD); range 1 - 36 days] after the [^{18}F]FDG PET/CT. In-house produced, GMP-compatible [^{68}Ga]Ga-DMALTO was used clinically according to §13.2b of the German Pharmaceuticals Act, which enables the use of novel radiopharmaceuticals for exploration of specific clinical questions under the physician's responsibility and based on an individual clinical decision. Accordingly, all patients were referred for experimental diagnostics by their treating medical specialists, who faced persistently increased infection parameters despite antibiotic use and an unmet diagnostic challenge that could not be solved sufficiently with standard diagnostic means. Although the possible location of the infectious lesions was frequently known, the intent was to receive more information about the actual bacterial colonization for reasons such as switching antibiotics regime or planning further surgical interventions. Smear results from driveline entry points, systemic inflammatory markers, and duration of antibiotic therapy were recorded for each patient at the time of both PET/CTs. All patients gave written informed consent to receive a [^{68}Ga]Ga-DMALTO PET/CT. The clinically-acquired data were then analyzed retrospectively with approval of the local ethics committee of Hannover Medical School (approval no. 9862_BO_K_2021).

PET/CT imaging acquisition and reconstruction: All studies were obtained on a dedicated PET/CT system (Siemens Biograph mCT 128 Flow; Siemens Knoxville, TN) equipped with an extended field-of-view PET component, a 128-slice spiral CT component, and a magnetically-driven table optimized for continuous scanning. For [^{18}F]FDG PET/CT imaging, 321 ± 16 MBq of [^{18}F]FDG were injected intravenously after 6 h of fasting and

confirmation that blood glucose levels were less than 8 mmol/L. After an uptake time of 60 min, whole-body PET scans were acquired as previously described [25].

Synthesis and labeling of [⁶⁸Ga]Ga-DMALTO was performed as described above. Following the regulations of the German Pharmaceuticals Act §13.2b, the indication for the exam and labeling of the [⁶⁸Ga]Ga-DMALTO tracers was done under the direct responsibility of the applying physician. [⁶⁸Ga]Ga-DMALTO PET/CT imaging started with a caudocranial low-dose whole-body CT (120kV, mA modulated, pitch 1.2, reconstructed axial slice thickness 5.0 mm), which was performed for attenuation correction of PET acquisitions. Then, PET acquisition was started 10s before intravenous injection of 133 ± 20 MBq [⁶⁸Ga]Ga-DMALTO. The protocol consisted of three consecutive dynamic partial-body scans (head to proximal femora) using continuous bed motion at a speed of 2.0 mm/s for head, 0.6 mm/s for chest and abdomen, and 1.0 mm/s for legs and an additional partial-body scan after an uptake period of 120 min. All studies were reconstructed using time-of-flight and point-spread function TrueX information combined with an iterative algorithm (Ultra HD®, Siemens Healthcare; 2 iterations, 21 subsets, matrix 200; zoom 1.0; Gaussian filter of 2.0).

PET/CT image analysis: Transaxial PET, CT, and fused PET/CT images were analyzed both visually and semi-quantitatively on a dedicated workstation (syngo.via; V10B; Siemens Healthcare, Erlangen, Germany). PET images were visually evaluated by consensus of two experienced readers (DW and CC) for the presence of focally increased [¹⁸F]FDG and [⁶⁸Ga]Ga-DMALTO uptake related to LVAD or other infectious foci. A focus was graded as positive if it was significantly elevated versus background in both non-attenuation and attenuation-corrected images to avoid artifacts induced by dense implant material. For localization of LVAD-specific infection, the LVAD was subdivided into 4 components according to the International Society for Heart and Lung Transplantation recommendations [26]: (1) driveline entry point, (2) subcutaneous driveline pathway, (3) pump pocket, and (4) outflow tract.

Lesion tracer uptake was quantified by mean standardized uptake value (SUV_{mean}) and SUV_{peak} 15, 30, 45, and 120 min after injection of [⁶⁸Ga]Ga-DMALTO and 60 min after injection of [¹⁸F]FDG, respectively. For calculation of the SUV an individual 3D VOI (typically 10 mm in diameter) was manually placed around a focus on co-registered transaxial PET/CT images. For calculation of lesion

target-to-background ratio (TBR), the SUV_{peak} of each lesion was divided by the SUV_{mean} of blood-pool for TBR_{blood-pool} and by the SUV_{mean} of gluteal muscles for TBR_{muscle}. The nonspecific background in blood-pool was measured as mean from 3 regions of interest of fixed size (10 mm) placed in the mid lumen of the superior vena cava. Additionally, SUVs were obtained from abdominal wall contralateral to driveline entry point, liver, spleen, bone marrow, gluteal muscles, kidneys, and bladder.

Statistics: Statistical evaluation was performed with GraphPad Prism (version 5.0, La Jolla CA, USA) and SciPy Version 1.7.3 [27]. For the *in vitro* and *in vivo* data a two-tailed Student's unpaired *t*-test was chosen. Variances strongly deviated between two groups; therefore, a Welch's correction was done. For patient data continuous variables are expressed as mean ± SD. Categorical variables are presented with absolute and relative frequencies. Normal distribution was checked by a Shapiro-Wilk test. For between-group comparisons of parametric continuous data, *P* values were calculated from a paired, two-sided Student's *t*-test. The Spearman's rank correlation coefficient *r*_{ho} was used to assess the relationship between PET findings and clinical data (e.g. leukocyte number, C-reactive protein, and duration of antibiotic therapy). Level of significance was determined for all tests to *p* < 0.05 with *** *p* ≤ 0.001, ** *p* ≤ 0.01, * *p* ≤ 0.05, and ns *p* ≥ 0.05.

Results

The positron-emitting, bacteria-specific radiotracer [⁶⁸Ga]Ga-DMALTO shows suitable characteristics for *in vivo* PET imaging

DOTA-maltohexaose was coupled to the bifunctional chelator DOTA (Figure S5). Gallium-68 labeling was performed using purified eluate of a [⁶⁸Ge]Ge/[⁶⁸Ga]Ga generator in 1.5M HEPES buffer at 100 °C for 10 min. Kinetics were fast and radiochemical yield was high (96.9 ± 3.3%), obviating the need for further purification before *in vitro* and *in vivo* animal applications. The apparent molar radioactivity of [⁶⁸Ga]Ga-DMALTO was 10 - 20 GBq/μmol at the end of synthesis.

In vivo kinetics were determined by PET/CT in healthy mice. Following administration, dynamic images displayed rapid renal excretion of [⁶⁸Ga]Ga-DMALTO and fast clearance of nonspecific background activity (Figure 1A). Accumulation in the kidneys peaked at 4 min and in the absence of bacterial infection, most tracer was localized to the urinary bladder, with >75 %ID/g (percentage of total injected dose per gram tissue) there at 30 min and >90

%ID/g there after 60 min. No organ showed physiologic accumulation of the radiotracer and blood activity remained very low (Figure 1B – C, n = 3). In addition, no radiolabeled metabolites were detected in blood or urine according to radio-TLC and -HPLC analysis (Figure 1D). Rapid renal clearance, the absence of nonspecific accumulation, and radiotracer stability support feasibility of [^{68}Ga]Ga-DMALTO as

an *in vivo* tracer of bacterial infections. By contrast, *in vitro* radiotracer uptake assays demonstrated selective accumulation of [^{68}Ga]Ga-DMALTO in Gram-negative (*E. coli*) and Gram-positive (*B. subtilis*) bacteria. This uptake was not observed in cultured human macrophages, supporting selectivity bacteria (Figure 1E).

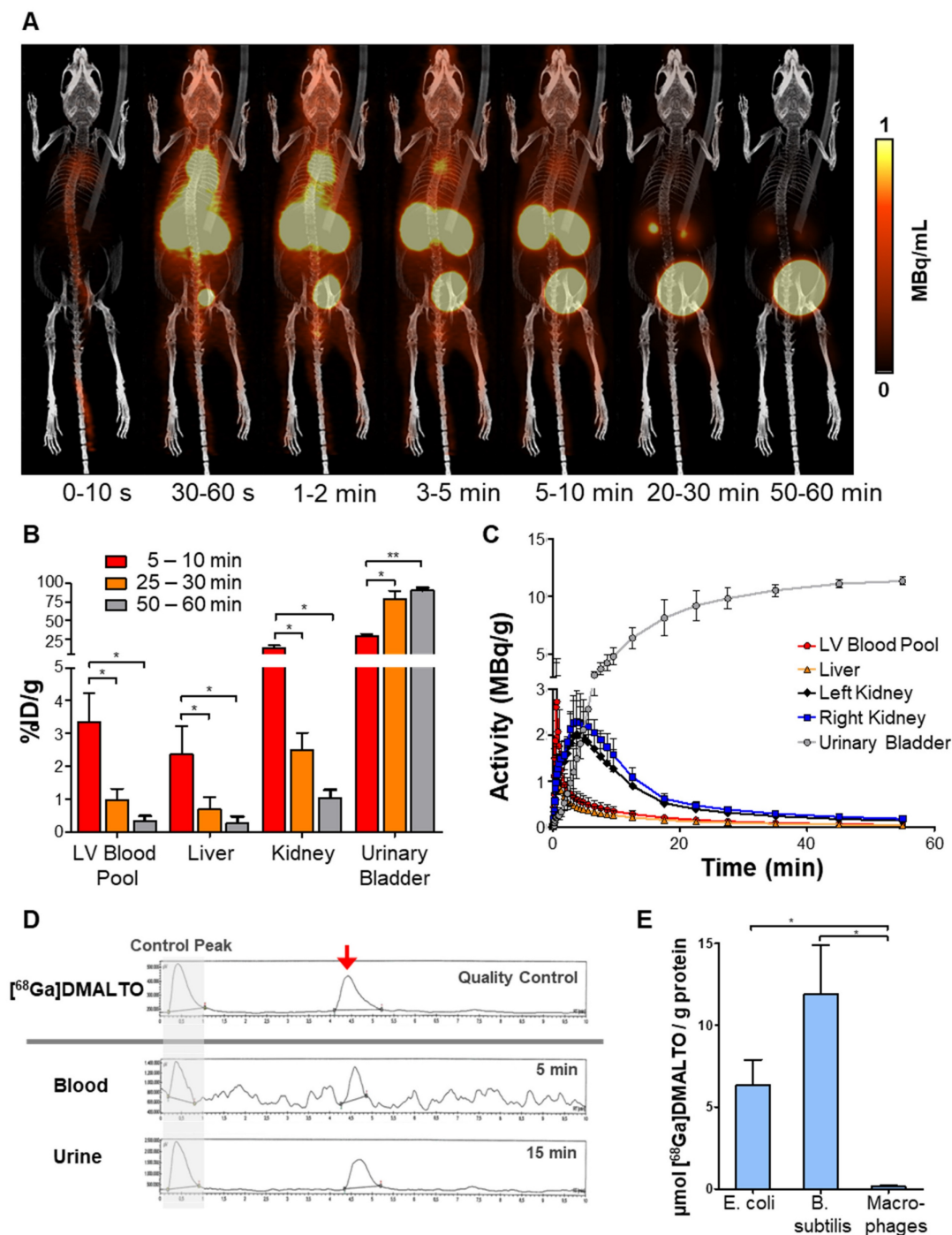

Figure 1. *In vivo* characterization of [^{68}Ga]Ga-DMALTO. (A) Representative 3D lateral maximum intensity projection fused PET/CT images at different time intervals after [^{68}Ga]Ga-DMALTO injection. (B) Tracer uptake (%ID/g) in blood and excreting organs at the respective time intervals. (C) Detailed time-activity curves of selected organs. (D) Representative high-performance liquid chromatograms from quality control of synthesized [^{68}Ga]Ga-DMALTO (top), blood (5 min), and urine (15 min) after *in vivo* injection (bottom) with matching peaks for the tracer product (red arrow) that are comparable to the early control peak (before retention on the HPLC column, indicated with grey background), and the absence of metabolite peaks. (E) *In vitro* tracer uptake in *E. coli* and *B. subtilis* compared to human macrophages. (* $p \leq 0.05$).

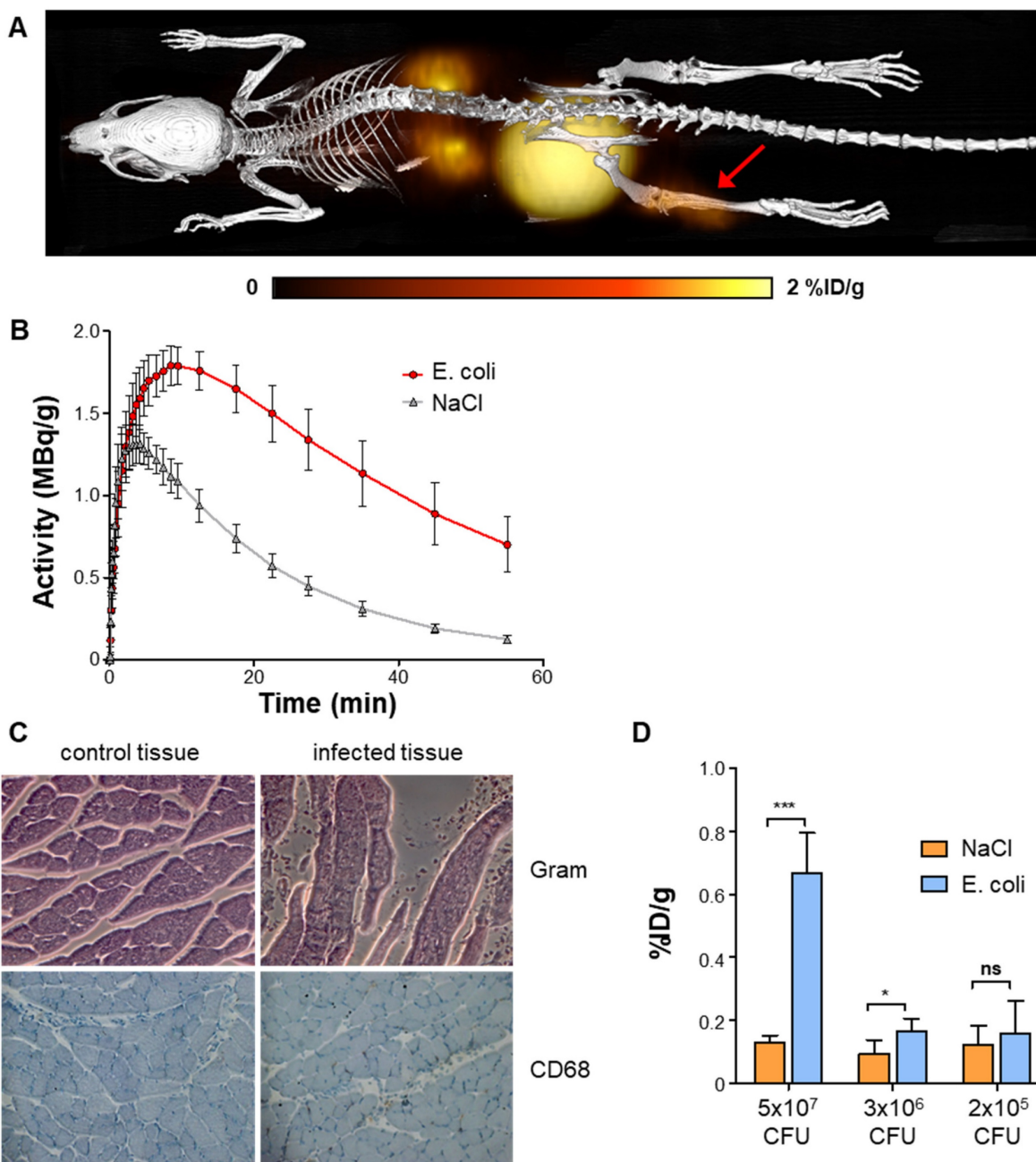

Figure 2. *In vivo* PET using [⁶⁸Ga]Ga-DMALTO in a mouse model of hindlimb bacterial infections. (A) Representative 3D dorsal maximum intensity projection fused PET/CT image at 60 min after [⁶⁸Ga]Ga-DMALTO injection, showing uptake in the *E. coli* infected hindlimb (red arrow). (B) Time-activity-curves in %ID/g for infected (*E. coli*) and negative control (NaCl) *gastrocnemius* muscles. (C) Histopathology of infected (right) and control (left) muscle, stained for bacteria (Gram, top) and monocytes (CD68, bottom). (D) [⁶⁸Ga]Ga-DMALTO accumulation in %ID/g using decreasing amounts of *E. coli* CFU.

[⁶⁸Ga]Ga-DMALTO identifies bacterial infection in mice

In vivo PET/CT was performed 24 h after *E. coli* inoculation into the *gastrocnemius* muscle of mice, at a time of clinically apparent unilateral hindlimb infection (Figure 2A). Focally elevated uptake of [⁶⁸Ga]Ga-DMALTO was observed at the site of infection compared to the saline-injected contralateral hindlimb as early as 2 min after injection, remaining significantly elevated until the end of dynamic

imaging (Figure 2B; 0.70 ± 0.15 vs. 0.13 ± 0.02 %ID/g at 60 min, $p < 0.0001$, $n = 10$). Histopathology confirmed the presence of bacteria, tissue injury, and monocyte infiltration at the site of infection (Figure 2C). The *in vivo* [⁶⁸Ga]Ga-DMALTO signal was dependent on the amount of bacteria in the target region (Figure 2D), as signal decreased with decreasing doses of inoculated *E. coli* CFU and remained detectable down to a concentration of 3×10^6 CFU, when compared to the non-infected hindlimb ($p = 0.0143$, $n = 6$).

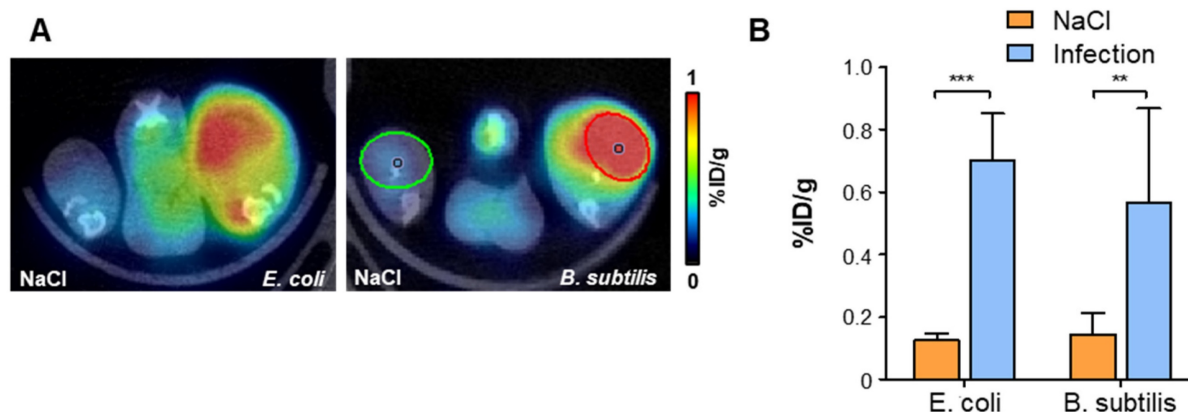

Figure 3. *In vivo* PET using $[^{68}\text{Ga}]\text{Ga-DMALTO}$ in comparison with Gram-positive bacterial infections (A) Representative transaxial PET/CT images showing significant unilateral hindlimb $[^{68}\text{Ga}]\text{Ga-DMALTO}$ accumulation at sites of *E. coli* and *B. subtilis* infection. (B) $[^{68}\text{Ga}]\text{Ga-DMALTO}$ accumulation in %ID/g in infected (*E. coli* or *B. subtilis*) and contralateral (NaCl) hindlimbs. (** $p \leq 0.001$, ** $p \leq 0.01$, * $p \leq 0.05$, ns = $p \geq 0.05$).

To determine the feasibility of using $[^{68}\text{Ga}]\text{Ga-DMALTO}$ for detection of Gram-positive bacteria, a second series of animals was studied using *B. subtilis* (Figure 3A – B). Similar to *E. coli*, significantly elevated uptake of $[^{68}\text{Ga}]\text{Ga-DMALTO}$ was observed in infected muscle (0.57 ± 0.30 vs. 0.14 ± 0.07 %ID/g, $p = 0.0019$, $n = 10$).

Unlike the glucose analogue $[^{18}\text{F}]\text{FDG}$, $[^{68}\text{Ga}]\text{Ga-DMALTO}$ is specific for bacterial infection versus aseptic hindlimb inflammation

To determine whether $[^{68}\text{Ga}]\text{Ga-DMALTO}$ could distinguish between a bacterial infection and aseptic inflammation, we injected lipopolysaccharide (LPS) intramuscularly into the *gastrocnemius* muscle of mice to generate a local inflammatory response. In this model, serial $[^{18}\text{F}]\text{FDG}$ imaging revealed sustained inflammation over 1-7 d after LPS administration, with maximal PET signal at day 3 (Figure S6). We compared uptake of $[^{68}\text{Ga}]\text{Ga-DMALTO}$ with uptake of $[^{18}\text{F}]\text{FDG}$. $[^{68}\text{Ga}]\text{Ga-DMALTO}$ showed low uptake at the site of LPS (Figure 4A), which was not statistically different from the non-inflamed contralateral site (Figure 4D; 0.36 ± 0.12 vs. 0.25 ± 0.12 %ID/g, $p = 0.1844$, $n = 5$). By contrast, $[^{18}\text{F}]\text{FDG}$ accumulation was significantly elevated in both aseptic inflamed hindlimbs (Figure 4C) and upon *E. coli* infection (Figure 4D). In fact, the amplitude of $[^{18}\text{F}]\text{FDG}$ signal was not different between aseptic inflammation (2.68 ± 0.60 vs. 1.21 ± 0.35 %ID/g, $p = 0.0015$, $n = 5$) and bacterial infection (2.38 ± 0.41 vs. 0.81 ± 0.19 %ID/g, $p < 0.0001$, $n = 5$; Figure 4D). Of note, nonspecific accumulation of $[^{18}\text{F}]\text{FDG}$ in muscle and bone marrow further complicated the isolation of the inflammation signal, while $[^{68}\text{Ga}]\text{Ga-DMALTO}$ images generally showed very low background. Unlike $[^{18}\text{F}]\text{FDG}$, $[^{68}\text{Ga}]\text{Ga-DMALTO}$ uptake was significantly different between bacterial infection and

aseptic inflammation (Figure 3F; $p \leq 0.0001$). Immunostaining confirmed the presence of CD68-positive macrophages and Ly6G-positive granulocytes in the LPS-injected muscle (Figure 4G).

GMP-compatible radiosynthesis of $[^{68}\text{Ga}]\text{Ga-DMALTO}$ is feasible

For compliance with GMP, further optimization of the radiosynthesis was needed to provide $[^{68}\text{Ga}]\text{Ga-DMALTO}$ for clinical application in patients. With an automated radiosynthesizer (GAIA[®], Elysia-Raytest, Germany), a validated, robust, and reproducible method was established (RCY of 75% with a coefficient of variation of 0.195). Based on the monographs of the European Pharmacopeia (Ph. Eur.), a complete quality control was developed and validated. Each production batch was tested for radiochemical identity and purity (17.0 ± 4.3 MBq/mL, $98.0 \pm 1.6\%$ of $[^{68}\text{Ga}]\text{Ga-DMALTO}$), radionuclide purity by γ -spectroscopy ($\geq 99.999\%$ of $[^{68}\text{Ga}]\text{Ga}$), pH (4.9 ± 0.5), sterility, bacterial endotoxins (<1 I.E./mL), and residual solvents (39.1 ± 8.1 mg/mL ethanol). All results were within the required specifications, enabling clinical application of the radiotracer.

Biodistribution of $[^{68}\text{Ga}]\text{Ga-DMALTO}$ in humans confirms renal clearance and low background tissue signal

Early clinical application of $[^{68}\text{Ga}]\text{Ga-DMALTO}$ was in patients with LVAD infection who showed persistently elevated infection parameters despite antibiotic use. All studied LVAD recipients ($n = 8$) tolerated $[^{68}\text{Ga}]\text{Ga-DMALTO}$ examination well. No drug-related pharmacologic effects or physiologic responses occurred and no patient reported any new symptoms during injection and 2.5 h of follow-up. In accordance with biodistribution of

[⁶⁸Ga]Ga-DMALTO in mice, dynamic [⁶⁸Ga]Ga-DMALTO PET images in patients showed renal clearance of the tracer with a peak activity in urinary bladder after 30 min. Blood-pool clearance was markedly slower in humans versus mice, emphasizing the need for later imaging time points to allow for sufficient reduction of background signal. Due to lack of specific uptake in human tissue, low signal was present outside of vascular structures and excreting organs from 30 min after [⁶⁸Ga]Ga-DMALTO injection (Figure 5A – E).

[⁶⁸Ga]Ga-DMALTO identifies bacterial LVAD infection

Seven of eight LVAD recipients had antibiotic therapy which started prior to [⁶⁸Ga]Ga-DMALTO

PET/CT (average 10 days; range, 1 – 35 days). Pre-test probability for driveline infection was high in the majority of patients (n = 7) based on the following criteria: 1) proof of bacteria at driveline entry point smears, 2) presence of local signs of infection e.g. redness, swelling, local hyperthermia and exudation, 3) detectable [¹⁸F]FDG-uptake at driveline entry point at a prior PET scan. One LVAD recipient met none of the criteria and served as a low probability comparison. All patients with high pretest probability demonstrated visually detectable, focal [⁶⁸Ga]Ga-DMALTO uptake at the driveline entry point, suggestive of the presence of bacteria and LVAD-specific infection (Figure 6A – D).

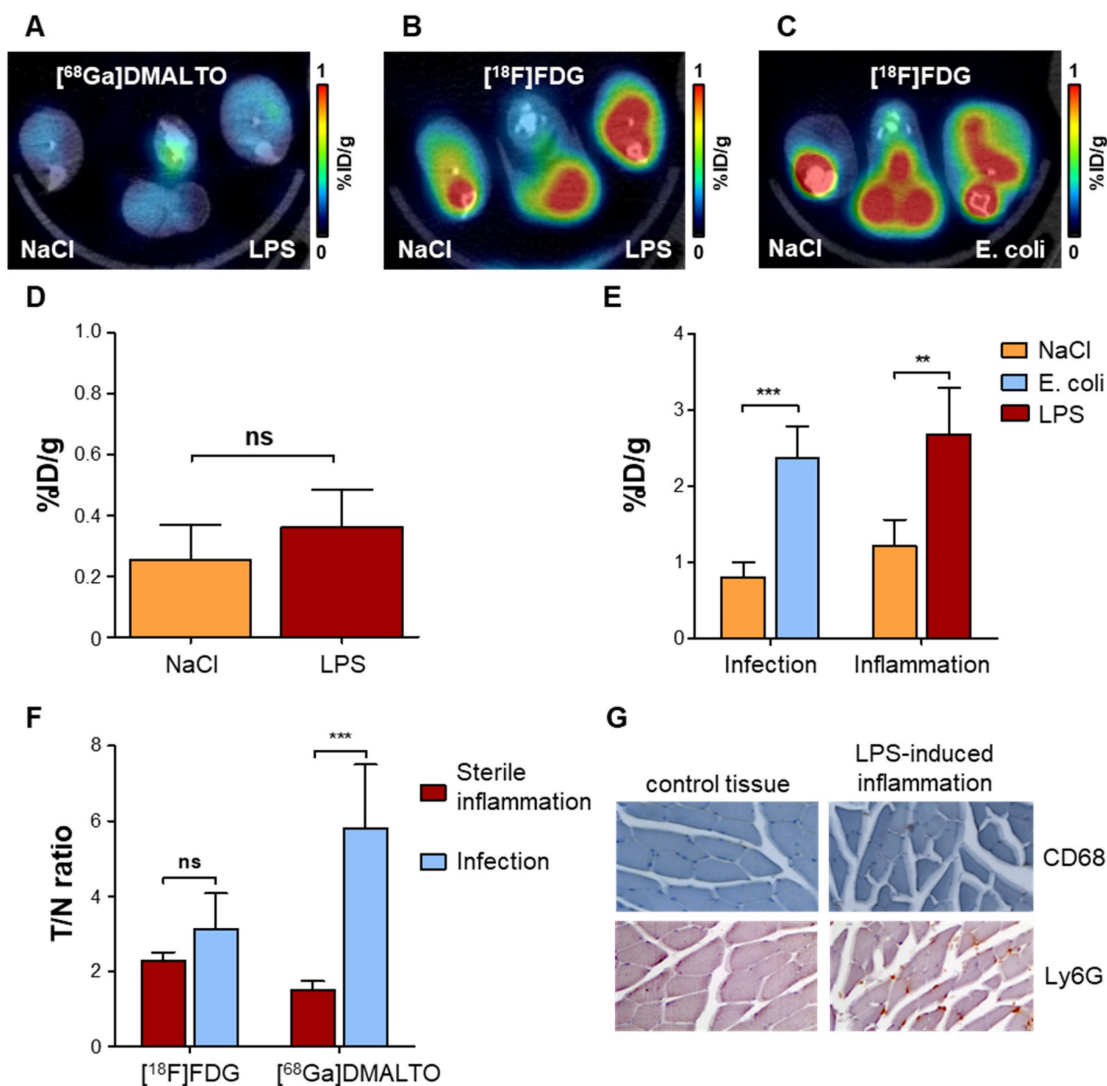

Figure 4. *In vivo* PET using [⁶⁸Ga]Ga-DMALTO for specific detection of bacterial infection versus sterile inflammation. (A) Representative transaxial PET/CT image showing the absence of unilateral [⁶⁸Ga]Ga-DMALTO signal elevation in LPS-induced aseptic inflammation. (B) Representative transaxial PET/CT image showing elevated [¹⁸F]FDG uptake in aseptically inflamed hindlimb muscle, along with non-specific uptake in bone marrow and remote muscles. (C) Representative transaxial PET/CT image showing elevated [¹⁸F]FDG uptake in *E. coli*-infected hindlimb muscle, along with non-specific uptake in bone marrow and remote muscles, similar to aseptic inflammation of panel C. (D) [⁶⁸Ga]Ga-DMALTO uptake in %ID/g for aseptically inflamed versus contralateral hindlimb. (E) [¹⁸F]FDG uptake in %ID/g for models of aseptic inflammation and *E. coli*-induced infection. (F) Relative uptake differences (target/nontarget ratio, T/N ratio) for [¹⁸F]FDG and [⁶⁸Ga]Ga-DMALTO in both models. (G) Histopathology of aseptically inflamed (right) and control (left) muscle, stained for monocytes (CD68, top) and granulocytes (Ly6-G, bottom). (***) $p \leq 0.001$, (**) $p \leq 0.01$, (*) $p \leq 0.05$, ns = $p \geq 0.05$.

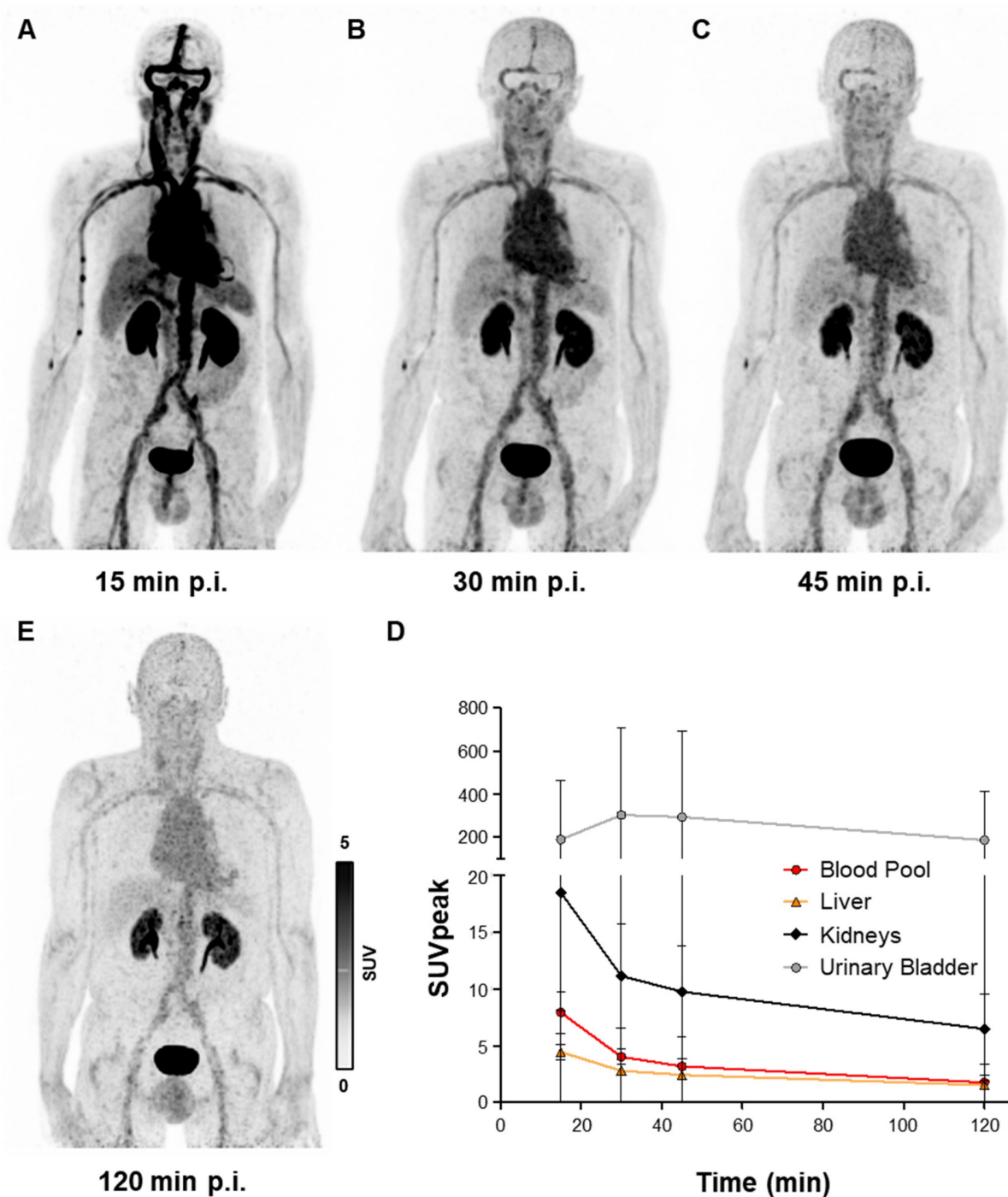

Figure 5. Human biodistribution of $[^{68}\text{Ga}]\text{Ga-DMALTO}$. Anterior maximum intensity projection PET images of a 62-year-old male LVAD recipient, showing biodistribution of $[^{68}\text{Ga}]\text{Ga-DMALTO}$ (A) at 15 min, (B) 30 min, (C) 45 min, and (D) 120 min post injection (p.i.). (E) Time-activity curves of blood and excreting organs.

A total of 11 different bacterial strains were identified in driveline entry point smears. Four patients suffered from mixed infections with 2 or more pathogens, with *Staphylococcus* spp. being the most frequent (45%) and demonstrating – in case of *S. aureus* – the highest SUV values at driveline entry

points. Corresponding to renal tracer clearance, the absolute intensity of focal $[^{68}\text{Ga}]\text{Ga-DMALTO}$ uptake at driveline entry points decreased over time (Figure 6E), while contrast to background ($\text{TBR}_{\text{blood-pool}}$ and $\text{TBR}_{\text{muscle}}$) increased (Figure 6F – G).

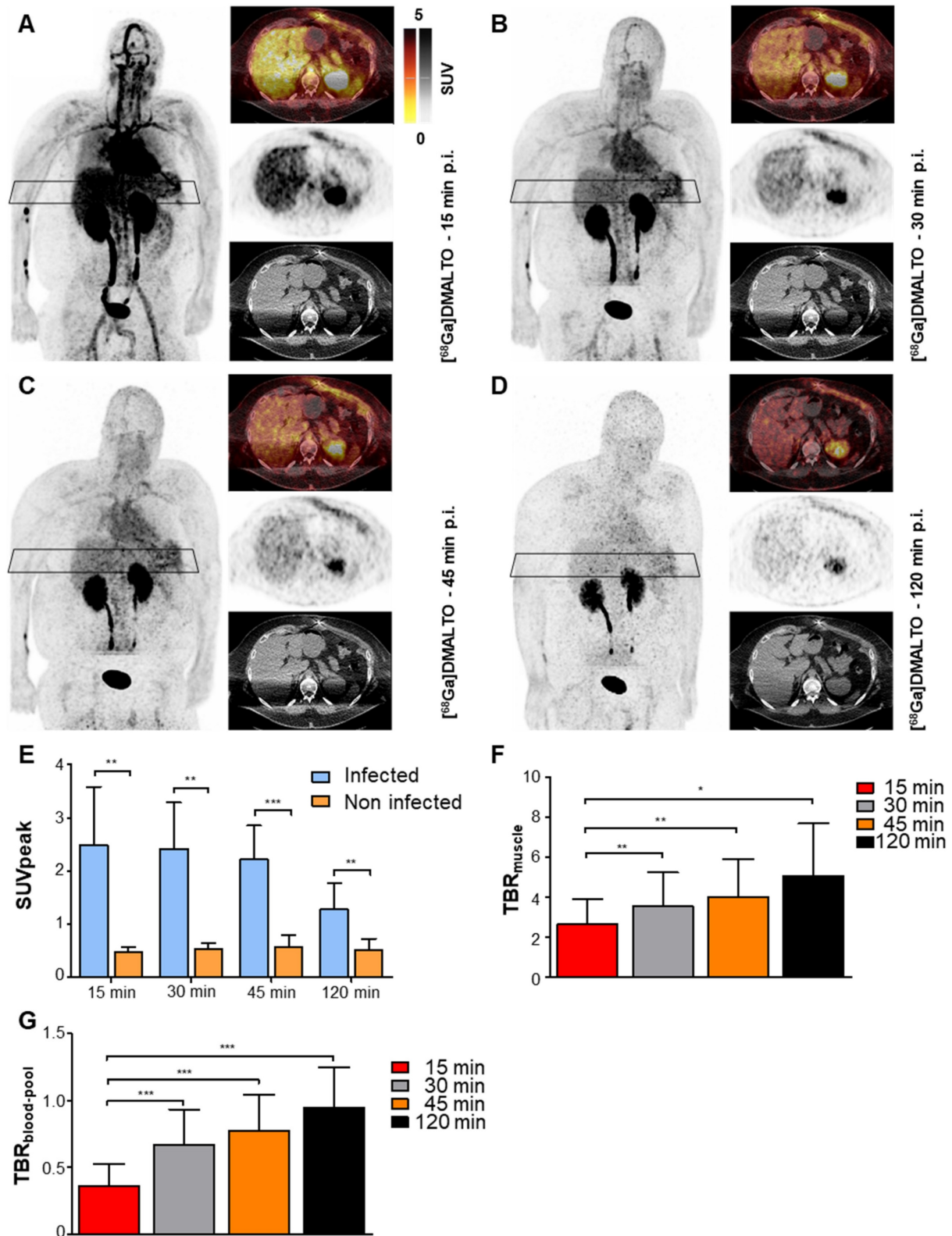

Figure 6. [⁶⁸Ga]Ga-DMALTO uptake in bacterial LVAD infection. (A–D) Anterior maximum intensity projections along with transaxial PET, CT, and fused PET/CT images of a male LVAD recipient with *Pseudomonas aeruginosa* and *Proteus mirabilis* device infection along the subcutaneous driveline pathway, at 15 min (A), 30 min (B), 45 min (C), and 120 min (D) p.i. (E) Comparison of [⁶⁸Ga]Ga-DMALTO uptake values at driveline entry point (infected) and at the contralateral abdominal wall (non-infected) in all patients with a microbiologically proven bacterial infection at the driveline entry point. (F) TBR_{muscle} and (G) TBR_{blood-pool} of [⁶⁸Ga]Ga-DMALTO at the infected driveline entry point.

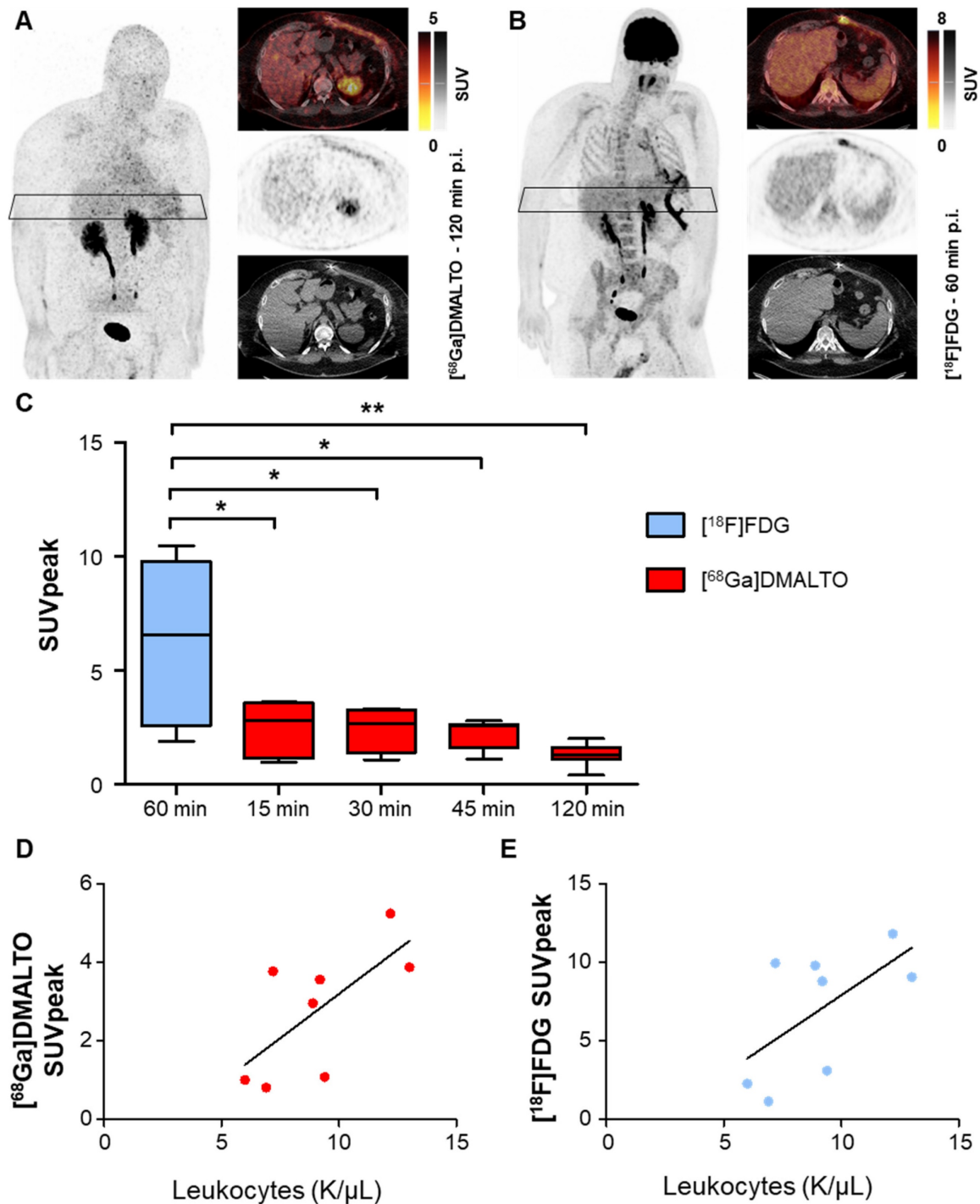

Figure 7. [⁶⁸Ga]Ga-DMALTO- and [¹⁸F]FDG-PET/CT in LVAD infection. Maximum intensity projections, PET, CT, and fused PET/CT images of (A) [⁶⁸Ga]Ga-DMALTO at 120 min and (B) [¹⁸F]FDG at 60 min p.i. in the same individual with LVAD infection shown in Figure 5, for comparison. (C) Tracer uptake of [⁶⁸Ga]Ga-DMALTO and [¹⁸F]FDG at the driveline entry point at different time points *post injection* in patients with proven bacterial driveline entry point infection. (D) Correlative analysis of leukocyte counts and [⁶⁸Ga]Ga-DMALTO (E) as well as [¹⁸F]FDG uptake at subcutaneous driveline pathway in patients with infection of this LVAD component.

Bacteria-specific [⁶⁸Ga]Ga-DMALTO signal is consistent with host immune response driven [¹⁸F]FDG signal in bacterial LVAD infection, but less intense

Visually detectable focal [⁶⁸Ga]Ga-DMALTO uptake at the site of infected LVAD driveline

co-localized with elevated [¹⁸F]FDG signal in all patients, as seen in a representative example in Figure 7A - B. Focal tracer uptake of [¹⁸F]FDG was significantly higher in infected LVAD components than the bacteria-specific [⁶⁸Ga]Ga-DMALTO signal at all time points (Figure 7C). Of note, correlative analysis revealed that [⁶⁸Ga]Ga-DMALTO uptake

along the subcutaneous driveline pathway correlated with systemic inflammatory markers at all timepoints (e.g., [⁶⁸Ga]Ga-DMALTO uptake 15 min post injection, C-reactive protein, $\rho = 0.71$, $p = 0.047$; leucocyte count, $\rho = 0.74$, $p = 0.037$, vs. [¹⁸F]FDG uptake 60 min. post injection, C-reactive protein, $\rho = 0.69$, $p = 0.058$; leucocyte count, $\rho = 0.50$, $p = 0.207$; Figure 7D – E).

Discussion

The presented work demonstrates the feasibility of a PET-radiotracer, [⁶⁸Ga]Ga-DMALTO, for specific and selective identification of bacteria in a translational setting from bench through experimental animals towards early human application. Robust synthesis of the radiopharmaceutical was established and adjusted to GMP requirements. *In vivo* imaging enabled the detection of bacterial infections in a mouse model and in LVAD patients as a typical clinical setting for noninvasive molecular imaging. The signal from the novel bacterial-specific radiotracer enabled discrimination between bacterial infection and aseptic inflammation.

Such specific *in vivo* detection of the localization and density of bacterial pathogens holds the potential to refine and individualize the management of infectious disease. Concurrent, clinically-employed radiopharmaceuticals for molecular imaging of infection and inflammation, such as radiolabeled white blood cells or the glucose analogue [¹⁸F]FDG, are mostly focused on immune cells, which define the host response to pathogens [3]. While this approach provide a robust signal that supports clinical feasibility for lesion detection, targeting the host response rather than the pathogen itself may limit diagnostic accuracy [28]. Aseptic inflammation or reparatory immune responses are difficult to distinguish from pathogen-induced immune activation, limiting specificity [29, 30]. By imaging the host response to infection, sensitivity may also be limited in immunosuppressed patients or other immunomodulatory conditions. Moreover, accumulation in physiologic niches of immune cells, such as the bone marrow, spleen, or lymph nodes may complicate image interpretation [29-31]. The standard PET radiopharmaceutical for clinical workup of certain infectious and inflammatory conditions is [¹⁸F]FDG, which is a glucose analog that enters mammalian cells via glucose transporters (GLUT). It is then phosphorylated by hexokinase, but not further metabolized, leading to metabolic trapping. Due to their increased glycolysis, inflammatory cells take up [¹⁸F]FDG avidly [29, 32, 33]. By contrast, maltohexaose, a maltodextrin, is used only by bacteria for energy metabolism, where it is taken up via the

maltodextrin transporter pathway. This transport system is absent in mammalian cells, turning maltohexaose derivatives, such as [⁶⁸Ga]Ga-DMALTO, into highly specific markers for bacterial pathogens [34]. However, due to prior experimental work, some specifics of maltohexaose handling need to be considered even in bacteria. While the maltodextrin transporter belongs to the family of selective ATP-binding-cassette (ABC)-transporters, it provides transmembraneous passage only to non-modified maltodextrins [15, 35, 36]. Due to radiosynthesis of [⁶⁸Ga]Ga-DMALTO, maltohexaose is altered at the reducing end, thereby limiting membrane transport. Yet, maltose-binding protein (MBP) is a highly abundant protein and is available to bind numerous variants of maltodextrins. Thereby, [⁶⁸Ga]Ga-DMALTO does not pass the cytoplasmic membrane for intracellular accumulation but remains bound to MBP on the surface. Nevertheless, as shown in our work, this is sufficient for specific visualization via PET/CT. Of note, serum stability, a potential concern for other maltodextrin-based radiopharmaceuticals [15], was not an issue for [⁶⁸Ga]Ga-DMALTO as shown by lack of metabolites in our study.

In prior experimental imaging work in preclinical models, maltohexaose was radiolabeled using fluorine-18, technetium-99m, or fluorescence markers [13, 14, 17]. While this enabled specific detection of infectious foci in rodents, with a target signal strength that was comparable to that of the present study, non-specific background signal was higher than in our current [⁶⁸Ga]Ga-DMALTO work, and a direct comparison of aseptic inflammation and bacterial infection was not performed. Accordingly, limited detection sensitivity and specificity are a possible explanation why the previously tested maltohexaose tracers have not yet been successfully translated to humans. Our data, on the other hand, show that labeling of [⁶⁸Ga]Ga-DMALTO with the radiometal [⁶⁸Ga]Gallium provides a tracer that is rapidly cleared via the kidneys in mice, enabling imaging with low background. Additionally, [⁶⁸Ga]Ga-DMALTO shows specific uptake in Gram-positive and Gram-negative bacteria, as shown by us in *E. coli* and *B. subtilis*, and by others in other clinically-relevant pathogens such as *Pseudomonas aeruginosa* or *Staphylococcus aureus* both as planktonic bacteria and within biofilms [13, 15, 17]. These data support the notion that [⁶⁸Ga]Ga-DMALTO may serve as a broad range marker of infection not only in experimental animals but also in humans.

For clinical testing, we chose LVAD infection as an accepted indication for PET imaging. Here, the driveline, which connects the external controller with

the internal pump, provides an entry point and pathway for the spread of bacteria, leading to infections that are difficult to manage. Infectious spread to internal device components is associated with poor outcome [2, 37]. The driveline exit site is accessible and can be swabbed for microbiological testing. This offers the opportunity for image signal validation – as demonstrated in our pilot group – in which all drivelines infected by various species were clearly visualized.

Our first-in-human application of [⁶⁸Ga]Ga-DMALTO provided other valuable insights. First, the blood-pool clearance in our patients was slower compared to mice, requiring adjustment of the optimal imaging time point. Whether this observation reflects species-specific differences or effects of advanced heart failure on renal clearance remains to be determined and should be evaluated in future studies including healthy subjects and other patient cohorts. Second, signal strength for [⁶⁸Ga]Ga-DMALTO was lower when compared to [¹⁸F]FDG in patients. This may reflect the density of immune cells at the site of infection taking up [¹⁸F]FDG which is presumably larger than that of only the infectious agent taking up [⁶⁸Ga]Ga-DMALTO.

It should be noted that the LVAD patients had a longstanding history of slowly evolving, chronic infections with multiple prior therapies, including antibiotic therapy at the time of imaging. All of this may have influenced the bacteria-specific [⁶⁸Ga]Ga-DMALTO signal by reducing the number of viable pathogens, while the host immune response identified by the [¹⁸F]FDG signal was still active. In our small group of patients, results influenced clinical decisions on an individual level, where detected foci of [⁶⁸Ga]Ga-DMALTO accumulation were targeted by surgical revision if possible, or led to prolonged antibiotic therapy.

The initial human studies provide a foundation and generate further hypotheses for follow-up prospective clinical work, which will need to explore [⁶⁸Ga]Ga-DMALTO signal strength in humans in more depth, including e.g. healthy subjects, settings of untreated focal infection, and serial imaging prior to, and in response to, anti-infectious therapy. Such work will then help to define the potential future clinical role of direct bacteria-targeted imaging. With reference to the lower signal strength for [⁶⁸Ga]Ga-DMALTO compared to [¹⁸F]FDG in our patients, it should be noted that a weaker signal may limit the sensitivity for detection in this setting, but at the same time, it may be specific for the presence of bacteria, and thereby be differently linked to outcome and to the benefit of certain therapeutic interventions.

Ultimately, and given the advent of ultra-sensitive, very low dose total-body PET systems [38], a combination of pathogen-targeted and host immune system-targeted tracers may be employed for an in-depth analysis of the host-pathogen interface. This approach may provide even more personalized, non-invasive monitoring of anti-infective therapy and guidance of individualized therapy, providing a faster and more direct readout of treatment efficacy than conventional diagnostics such as biopsy and cell culture. While the half-life of [⁶⁸Ga]Gallium limits late time point imaging, [⁶⁸Ga]Gallium labeled radiotracers typically benefit from rapid renal clearance and low background signal due to low lipophilicity of the radiometal complexes. Furthermore, the DOTA-chelator of [⁶⁸Ga]Ga-DMALTO enables novel therapy approaches with β-emitting radionuclides (like yttrium-90 and lutetium-177) or α-emitting radionuclides (like actinium-225 and bismuth-213) are potential future theranostic applications in patients similar to those in oncology for complex infections where standard therapies do not work anymore. Radioimmunotherapy has, for example, been shown to be effective against infections and biofilms *in vitro* and in *in vivo* mouse models [39-41], which might be transferable to other radiotracers and enable bacteria-specific radiotheranostics.

In conclusion, our translational work establishes an easy-to-synthesize radiolabeled maltodextrin, [⁶⁸Ga]Ga-DMALTO as a clinically-feasible and valid radiopharmaceutical for specific, targeted PET imaging of bacterial pathogens in LVAD patients. This lays the groundwork for subsequent efforts to determine the clinical benefit of bacteria-targeted *in vivo* imaging in individualized infection medicine.

Abbreviations

[¹⁸F]FDG: 2-¹⁸Fluoro-2-deoxy-D-glucose; [⁶⁸Ga]Ga-DMALTO: [⁶⁸Ga]Gallium-DOTA-maltohexaose; ABC: ATP-binding-cassette; CFU: colony forming units; CT: computed tomography; GLUT: glucose transporter; GMP: good manufacturing practice; HPLC: high performance liquid chromatography; ID: injected dose; LPS: lipopolysaccharide; LVAD: left ventricular assist device; MBP: maltose-binding protein; MRI: magnetic resonance imaging; PET: positron emission tomography; Ph. Eur.: European Pharmacopeia; p.i.: post injection; RCY: radiochemical yield; SD: standard deviation; SPECT: single photon emission computed tomography; SUV: standardized uptake value; TBR: target-to-background; TLC: thin layer chromatography; T/N: target/nontarget; VOI: volume of interest.

Supplementary Material

Supplementary figures.

<https://www.thno.org/v16p5788s1.pdf>

Acknowledgments

The authors thank Dr. Niren Murthy and Dr. Xiaojian Wang (Department of Bioengineering, University of California, Berkeley, CA) for providing azide-functionalized maltohexaose.

Funding

This research was supported by the Deutsche Forschungsgemeinschaft (DFG, German Research Foundation) – Project-ID INST 192/546-1 (Standardized Preclinical Molecular Imaging using Flexible Radiopharmaceuticals) and by internal project funding (HiLF) of Hannover Medical School (MHH).

Author contributions

Conceptualization: GJM, TLR, FMB; Methodology: SMW, DW, JTT, JPB, TLR; Investigation: SMW, DW, JTT, JPB, TLR, JSH, JDS; Visualization: SMW, DW, JTT, JPB, TLR; Funding acquisition: SMW, TLR, FMB; Project administration: TLR, FMB; Supervision: GJM, TLR, FMB, AR; Writing – original draft: SMW, DW; Writing – review & editing: JTT, TLR, FMB, JSH, JDS, AR.

Data availability

Data are available in the main text or supplementary materials. Additional source data will be provided by the corresponding author upon individual request.

Competing Interests

The authors have declared that no competing interest exists.

References

- Haidar G, Singh N. Fever of unknown origin. *N Engl J Med*. 2022; 386(5):463–77.
- Dilsizian V, Budde RPJ, Chen W, Mankad SV, Lindner JR, Nieman K. Best practices for imaging cardiac device-related infections and endocarditis: A JACC: Cardiovascular imaging expert panel statement. *JACC Cardiovasc Imaging*. 2022; 15(5):891–911.
- Polvoy I, Flavell RR, Rosenberg OS, Ohliger MA, Wilson DM. Nuclear imaging of bacterial infection: The state of the art and future directions. *J Nucl Med*. 2020; 61(12):1708–16.
- Chen X, Gallagher F, Sellmyer MA, Ordonez AA, Kjaer A, Ohliger M, et al. Visualizing bacterial infections with novel targeted molecular imaging approaches. *J Infect Dis*. 2023; 228(Suppl 4):S249–58.
- Welling MM, Paulusma-Annema A, Balter HS, Pauwels EK, Nibbering PH. Technetium-99m labeled antimicrobial peptides discriminate between bacterial infections and sterile inflammations. *Eur J Nucl Med*. 2000; 27(3):292–301.
- Wang Z, Ning X. Clinical diagnosis of bacterial infection via FDG-PET imaging. *Canadian Chemical Transactions*. 2013; 1(2):85–104.
- Skurnik D, Davis MR, Jr, Benedetti D, Moravec KL, Cywes-Bentley C, Roux D, et al. Targeting pan-resistant bacteria with antibodies to a broadly conserved surface polysaccharide expressed during infection. *J Infect Dis*. 2012;205(11):1709–18.
- Low PS, Henne WA, Doorneweerd DD. Discovery and development of folic-acid-based receptor targeting for imaging and therapy of cancer and inflammatory diseases. *Acc Chem Res*. 2008; 41(1):120–9.
- Turk MJ, Waters DJ, Low PS. Folate-conjugated liposomes preferentially target macrophages associated with ovarian carcinoma. *Cancer Lett*. 2004; 213(2):165–72.
- Petrik M, Haas H, Laverman P, Schrettl M, Franssen GM, Blatzer M, et al. 68Ga-triacetylfulsarinine C and 68Ga-ferrioxamine E for aspergillus infection imaging: Uptake specificity in various microorganisms. *Molecular Imaging and Biology*. 2014; 16(1):102–8.
- Ordonez AA, Wintaco LM, Mota F, Restrepo AF, Ruiz-Bedoya CA, Reyes CF, et al. Imaging enterobacterales infections in patients using pathogen-specific positron emission tomography. *Sci Transl Med*. 2021; 13(589)
- Petrik M, Umlaufova E, Raclavsky V, Palyzova A, Havlicek V, Pfister J, et al. (68)ga-labelled desferrioxamine-B for bacterial infection imaging. *Eur J Nucl Med Mol Imaging*. 2021; 48(2):372–82.
- Takemiya K, Ning X, Seo W, Wang X, Mohammad R, Joseph G, et al. Novel PET and near infrared imaging probes for the specific detection of bacterial infections associated with cardiac devices. *JACC Cardiovasc Imaging*. 2019; 12(5):875–86.
- Ning X, Seo W, Lee S, Takemiya K, Rafi M, Feng X, et al. PET imaging of bacterial infections with fluorine-18-labeled maltohexaose. *Angewandte Chemie International Edition*. 2014; 53(51):14096–101.
- Axer A, Herrmann S, Kehr G, Clases D, Karst U, Fischer-Riepe L, et al. Harnessing the maltodextrin transport mechanism for targeted bacterial imaging: Structural requirements for improved in vivo stability in tracer design. *ChemMedChem*. 2018; 13(3):241–50.
- Sohns JM, Bavendiek U, Ross TL, Bengel FM. Targeting cardiovascular implant infection: Multimodality and molecular imaging. *Circ Cardiovasc Imaging*. 2017; 10(12)
- Ning X, Lee S, Wang Z, Kim D, Stubblefield B, Gilbert E, et al. Maltodextrin-based imaging probes detect bacteria in vivo with high sensitivity and specificity. *Nature materials*. 2011; 10(8):602–7.
- Mindt TL, Schibli R. Cu(I)-catalyzed intramolecular cyclization of alkyne acids in aqueous media: A "click side reaction". *Journal of Organic Chemistry*. 2007; 72(26):10247–50.
- Antoni P, Malkoch M, Vamvounis G, Nyström D, Nyström A, Lindgren M, et al. Europium confined cyclen dendrimers with photophysically active triazoles. *Journal of Materials Chemistry*. 2008; 18:2545.
- Meyer GJ, Macke H, Schuhmacher J, Knapp WH, Hofmann M. 68ga-labelled DOTA-derivatised peptide ligands. *Eur J Nucl Med Mol Imaging*. 2004; 31(8):1097–104.
- Sezonov G, Joseleau-Petit D, D'Ari R. Escherichia coli physiology in luria-bertani broth. *J Bacteriol*. 2007; 189(23):8746–9.
- Satomi T, Ogawa M, Mori I, Ishino S, Kubo K, Magata Y, et al. Comparison of contrast agents for atherosclerosis imaging using cultured macrophages: FDG versus ultrasmall superparamagnetic iron oxide. *J Nucl Med*. 2013; 54(6):999–1004.
- Bosshart H, Heinzlmann M. THP-1 cells as a model for human monocytes. *Ann Transl Med*. 2016; 4(21):438.
- Thackeray JT, Bankstahl JP, Wang Y, Wollert KC, Bengel FM. Targeting amino acid metabolism for molecular imaging of inflammation early after myocardial infarction. *Theranostics*. 2016; 6(11):1768–79.
- Ernst D, Weiberg D, Baerlecken NT, Schlumberger W, Daehrich C, Schmidt RE, et al. Anti-MYC-associated zinc finger protein antibodies are associated with inflammatory atherosclerotic lesions on (18)F-fluorodeoxyglucose positron emission tomography. *Atherosclerosis*. 2017; 259:12–9.
- Hannan MM, Husain S, Mattner F, Danziger-Isakov L, Drew RJ, Corey GR, et al. International Society for Heart and Lung Transplantation. Working formulation for the standardization of definitions of infections in patients using ventricular assist devices. *J Heart Lung Transplant*. 2011; 30(4):375–84.
- Virtanen P, Gommers R, Oliphant TE, Haberland M, Reddy T, Cournapeau D, et al. SciPy 1.0: Fundamental algorithms for scientific computing in python. *Nature Methods*. 2020; 17(3):261–72.
- Lucignani G. The many roads to infection imaging. *Eur J Nucl Med Mol Imaging*. 2007; 34(11):1873–7.
- Palestro CJ. Nuclear medicine and the failed joint replacement: Past, present, and future. *World Journal of Radiology*. 2014; 6(7):446–58.
- Yue B, Tang T. The use of nuclear imaging for the diagnosis of periprosthetic infection after knee and hip arthroplasties. *Nucl Med Commun*. 2015; 36(4)
- Hughes DK. Nuclear medicine and infection detection: The relative effectiveness of imaging with 111In-oxine-, 99mTc-HMPAO-, and 99mTc-stannous fluoride colloid-labeled leukocytes and with 67Ga-citrate. *Journal of Nuclear Medicine Technology*. 2003; 31(4):196.
- Yu S. Review of 18F-FDG synthesis and quality control. *Biomedical Imaging and Intervention Journal*. 2006; 2(4):305.
- Jamar F, Buscombe J, Chiti A, Christian PE, Delbeke D, Donohoe KJ, et al. EANM/SNMMI guideline for 18F-FDG use in inflammation and infection. *Journal of Nuclear Medicine*. 2013; 54(4):647–58.
- Quioco FA, Spurlino JC, Rodseth LE. Extensive features of tight oligosaccharide binding revealed in high-resolution structures of the maltodextrin transport/chemosensory receptor. *Structure*. 1997; 5(8):997–1015.

35. Boos W, Shuman H. Maltose/maltodextrin system of escherichia coli: Transport, metabolism, and regulation. *Microbiology and Molecular Biology Reviews*. 1998; 62(1):204-29.
36. Campbell E, Jordan C, Gilmour R. Fluorinated carbohydrates for (18)F-positron emission tomography (PET). *Chem Soc Rev*. 2023; 52(11):3599-626.
37. Sommerlath Sohns JM, Kröhn H, Schöde A, Derlin T, Haverich A, Schmitto JD, et al. (18)F-FDG PET/CT in left-ventricular assist device infection: Initial results supporting the usefulness of image-guided therapy. *J Nucl Med*. 2020; 61(7):971-6.
38. Slart RHJA, Bengel FM, Akincioglu C, Bourque JM, Chen W, Dweck MR, et al. Total-body PET/CT applications in cardiovascular diseases: A perspective document of the SNMMI cardiovascular council. *J Nucl Med*. 2024
39. Ye Z, van der Wildt B, Nurmohamed FR, van Duyvenbode JFFH, van Strijp J, Vogely HC, et al. Radioimmunotherapy combating biofilm-associated infection in vitro. *Frontiers in Medicine*. 2024; 11
40. Johanna R, Nakouzi Antonio S, Alfred M, Frank B, Ekaterina D, Arturo C. Radiolabeled antibodies to bacillus anthracis toxins are bactericidal and partially therapeutic in experimental murine anthrax. *Antimicrob Agents Chemother*. 2009; 53(11):4860-8.
41. Dadachova E, Burns T, Bryan RA, Apostolidis C, Brechbiel MW, Nosanchuk JD, et al. Feasibility of radioimmunotherapy of experimental pneumococcal infection. *Antimicrob Agents Chemother*. 2004; 48(5):1624-9.